The GASTROLAB IMAGE GALLERY
INFLAMMATORY BOWEL DISEASE
CROHNS DISEASE



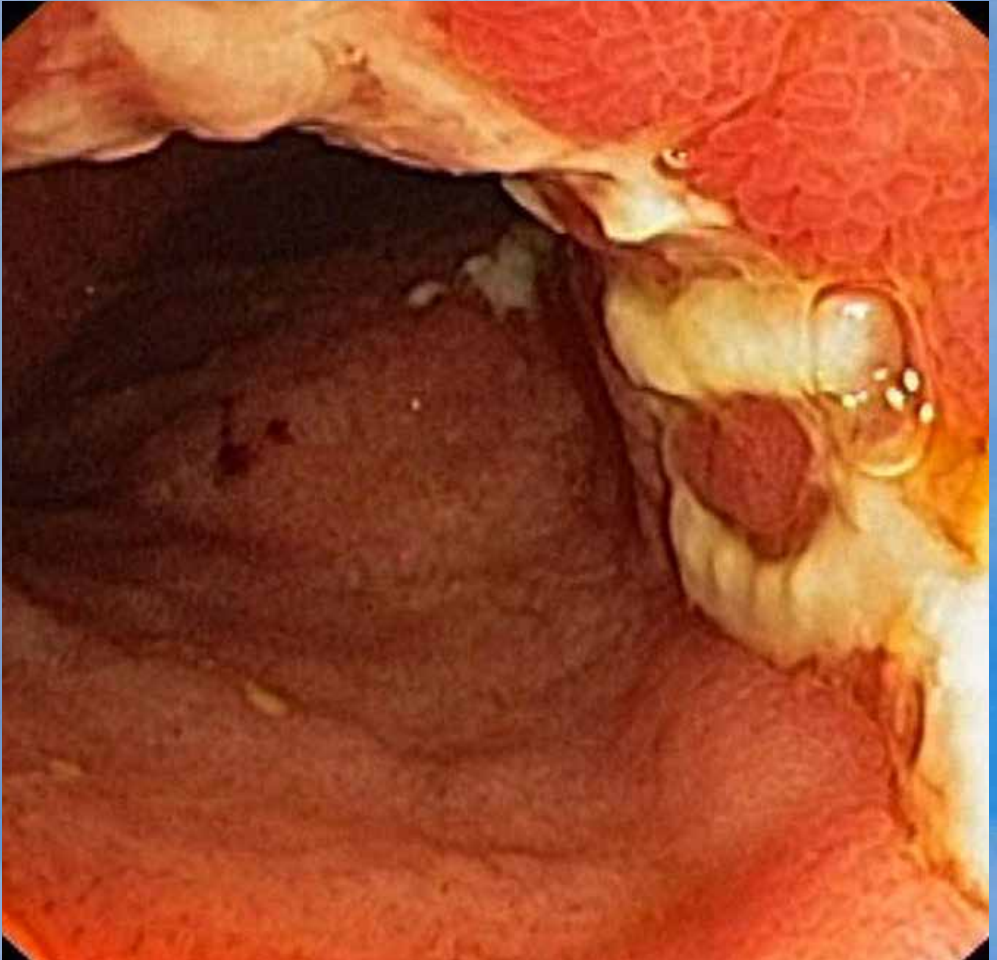

Crohns Disease in the Terminal
Ileum







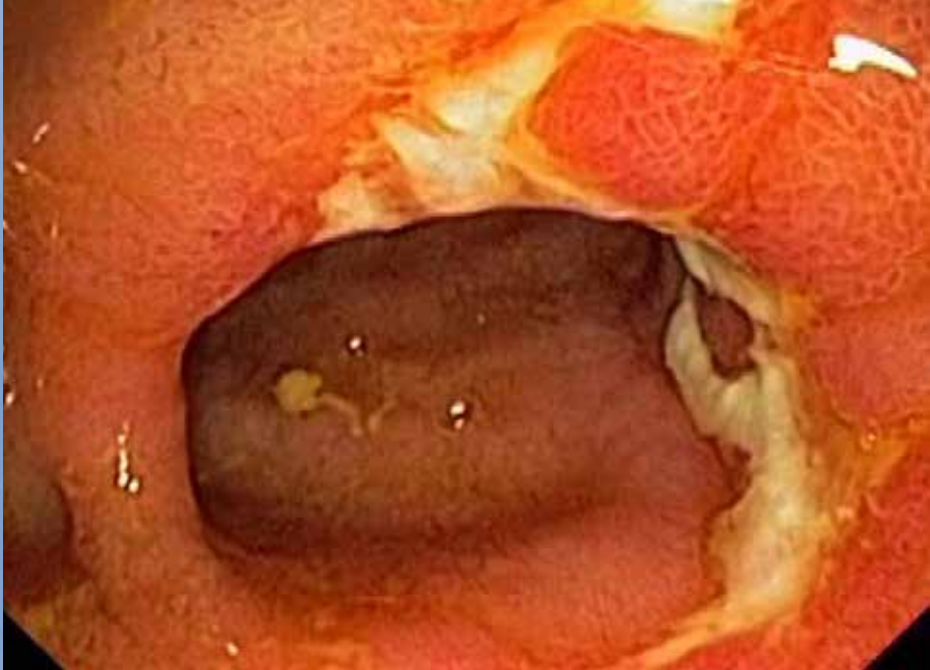

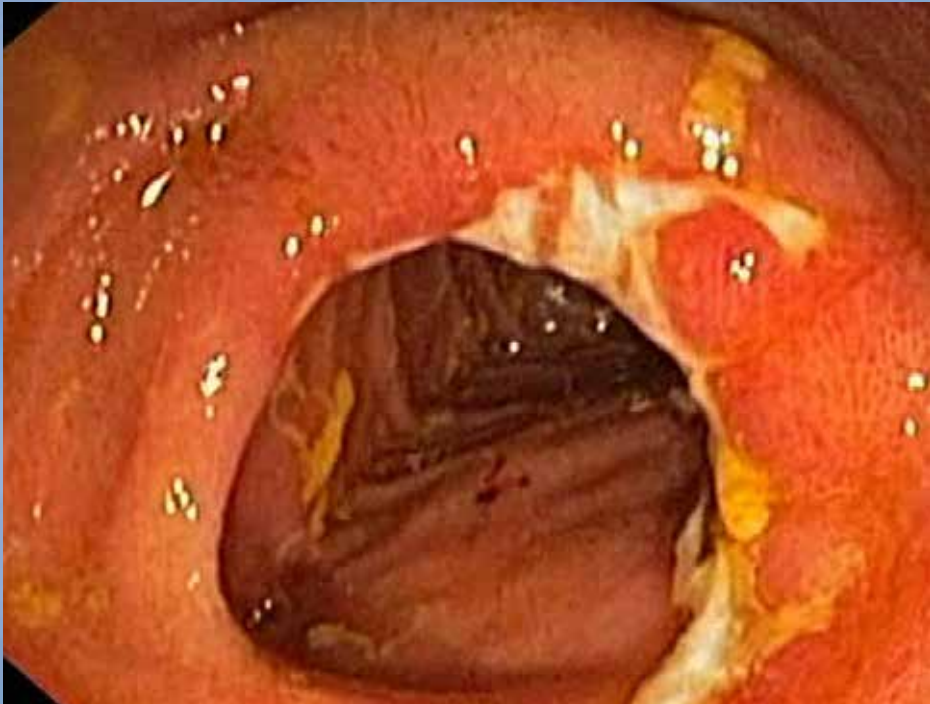

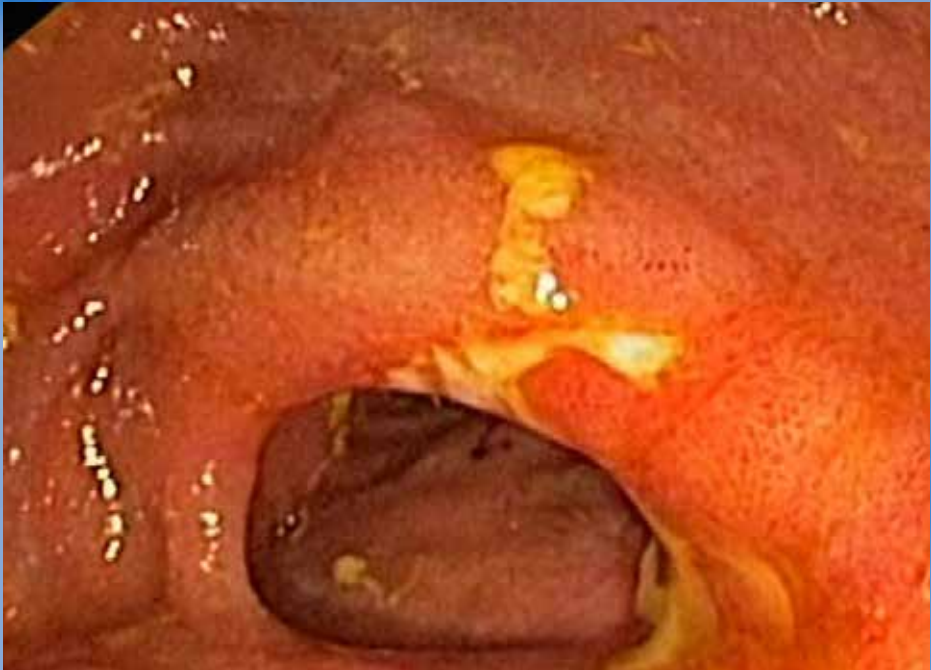

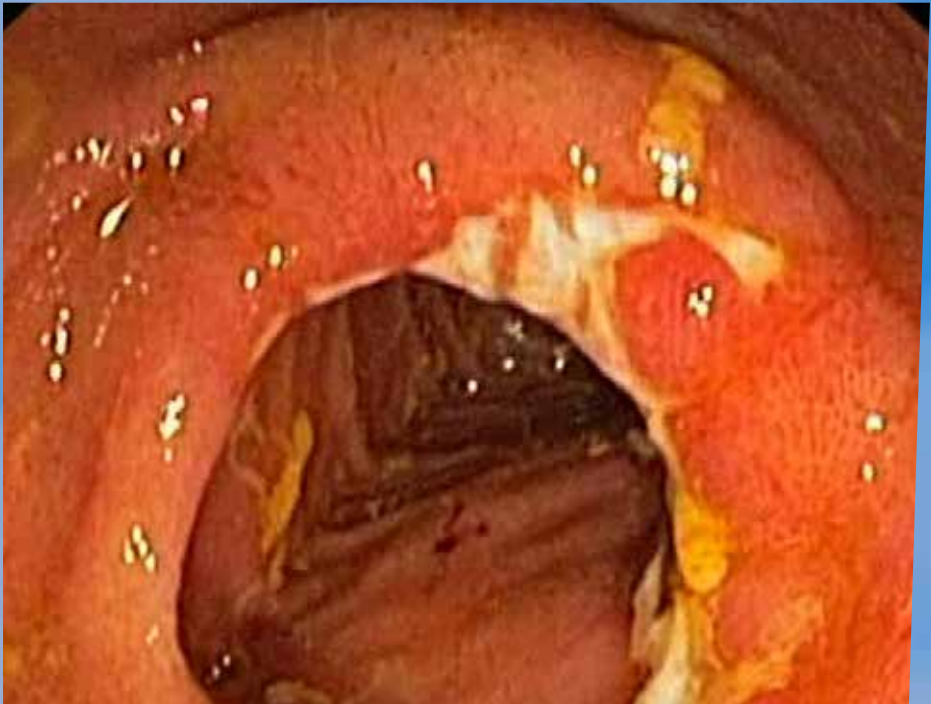

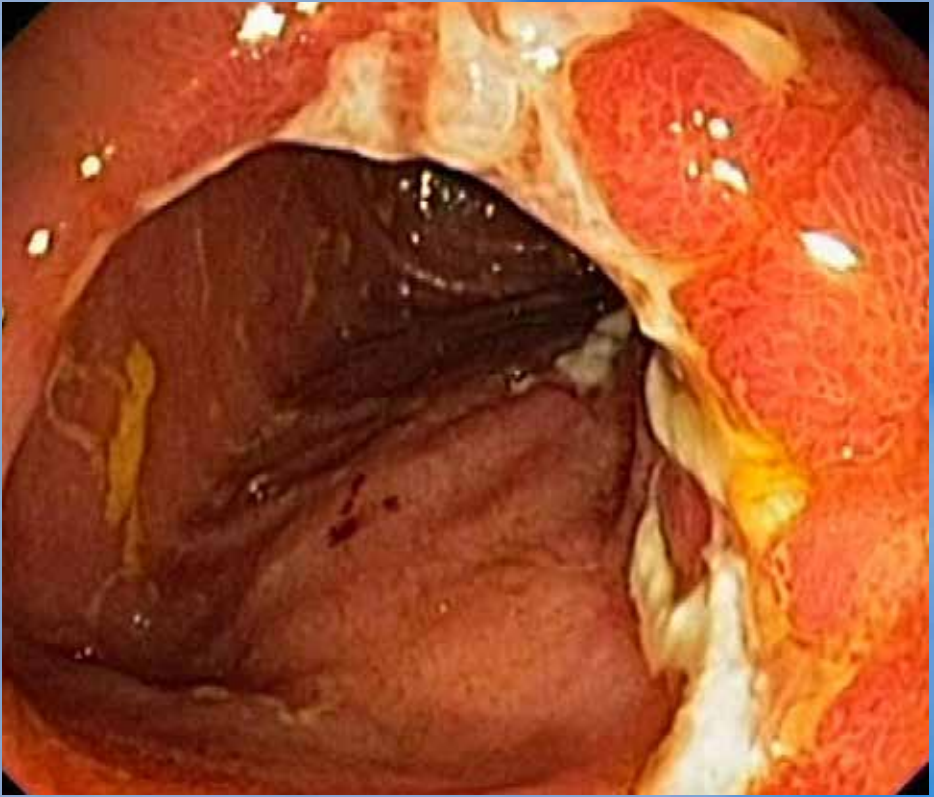

More images, videos and slide-shows:
<http://www.gastrolab.info/gallery.htm>

To publish these images, please contact
SciencePhotoLibrary
<http://www.sciencephoto.com/>