

The GASTROLAB IMAGE GALLERY
CAPSULE ENDOSCOPY
TERMINAL ILEUM



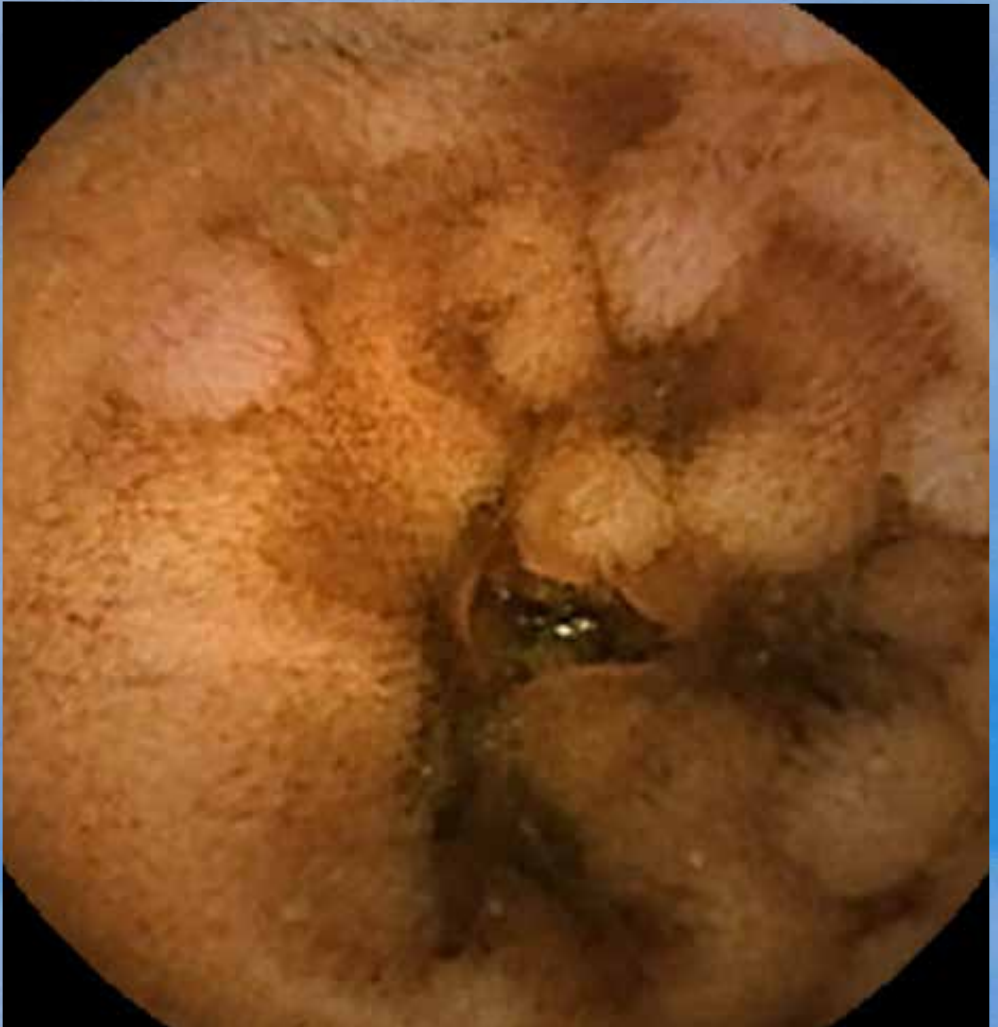

Lymphoid Hyperplasia in the
Terminal Ileum







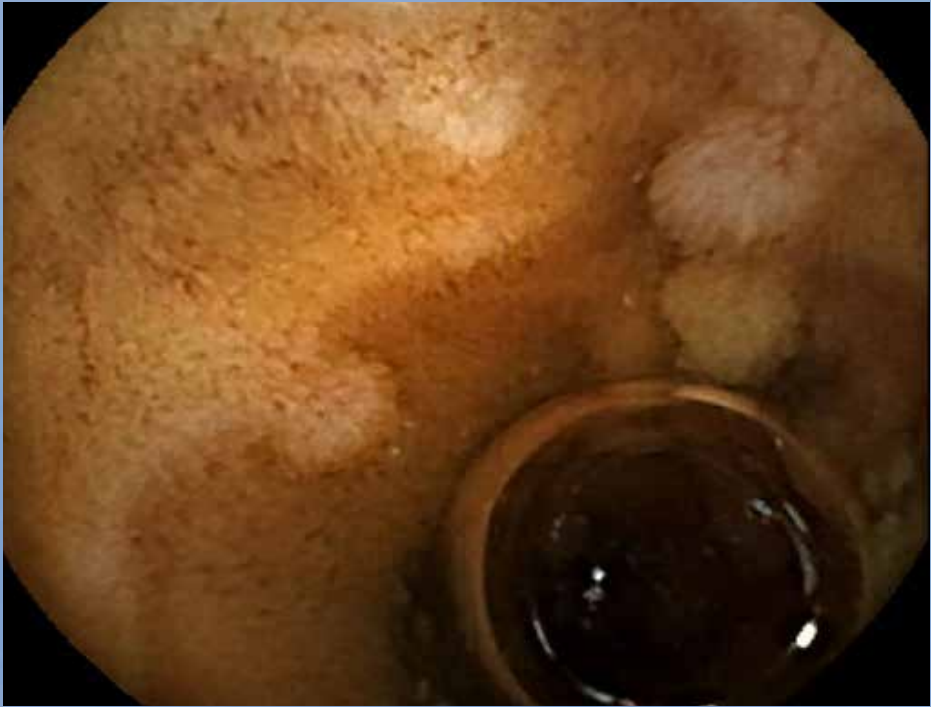

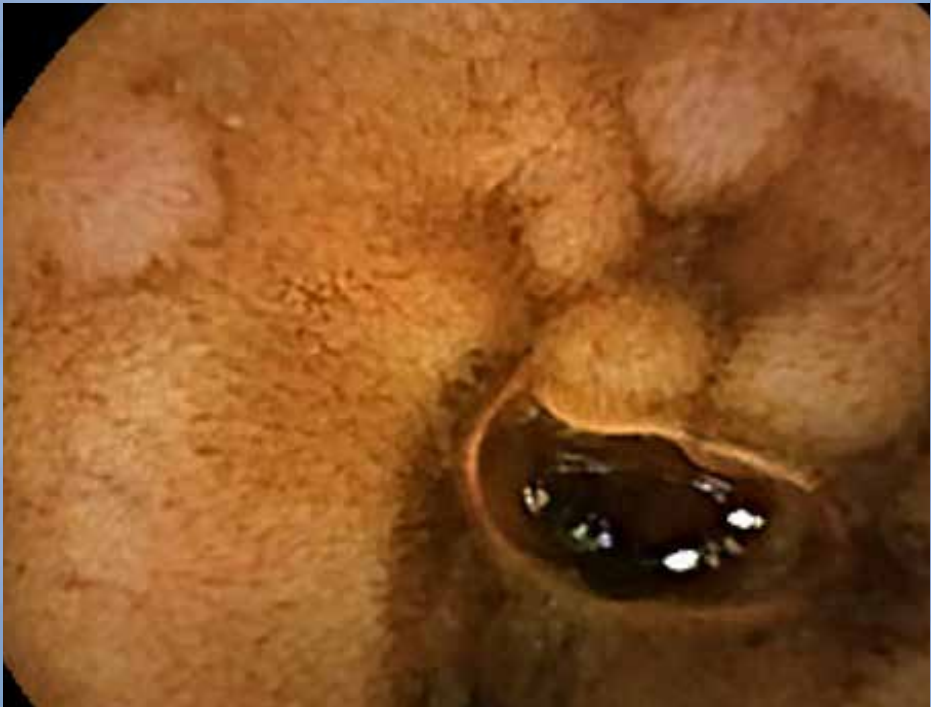

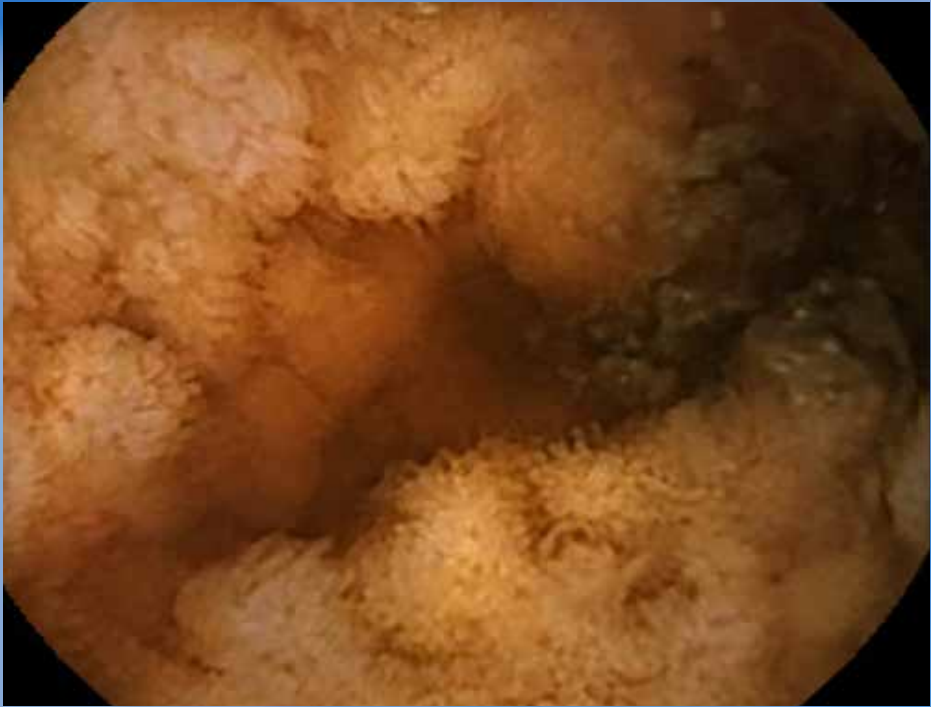

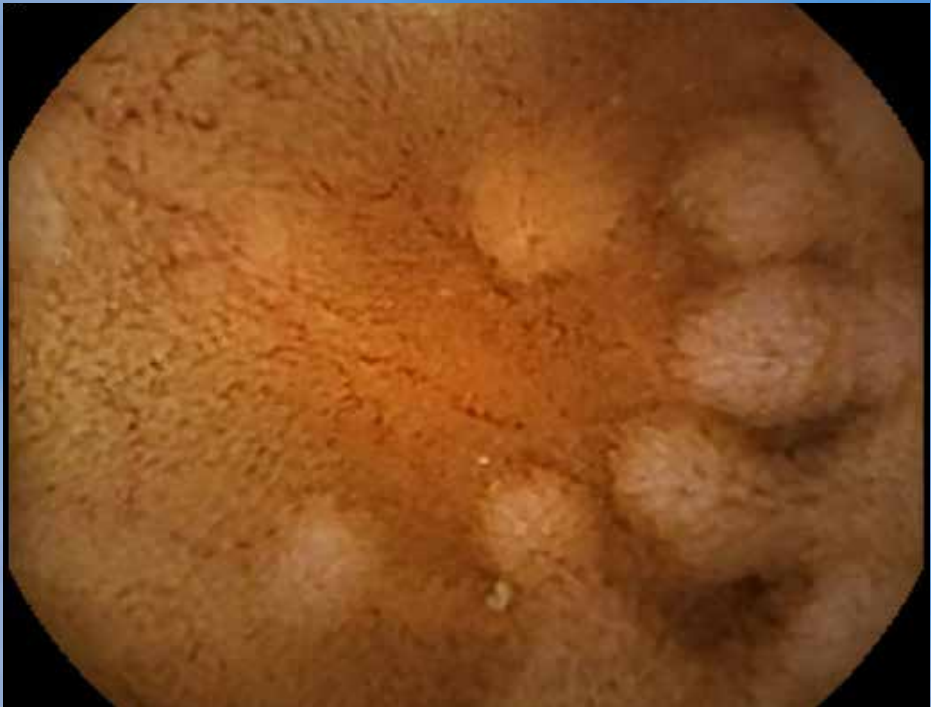

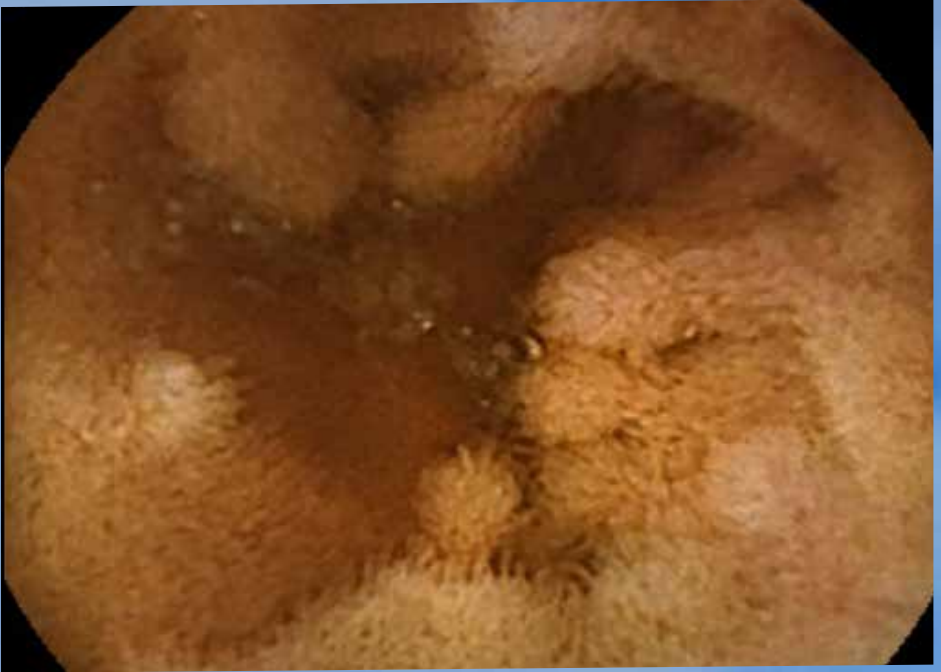

More images, videos and slide-shows:
<http://www.gastrolab.info/gallery.htm>

To publish these images, please contact
SciencePhotoLibrary
<http://www.sciencephoto.com/>