# The GASTROLAB IMAGE GALLERY

## DESCENDING DUODENUM



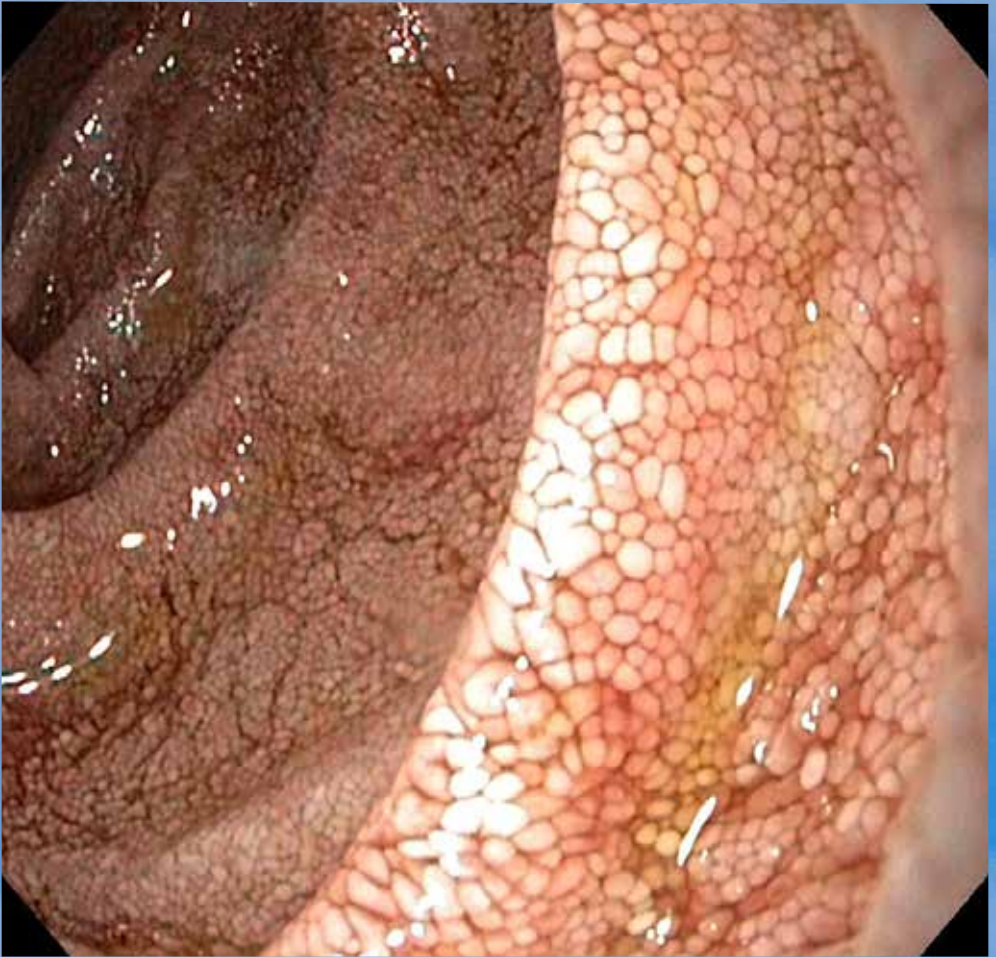

Whipples Disease in the  
Descending Duodenum







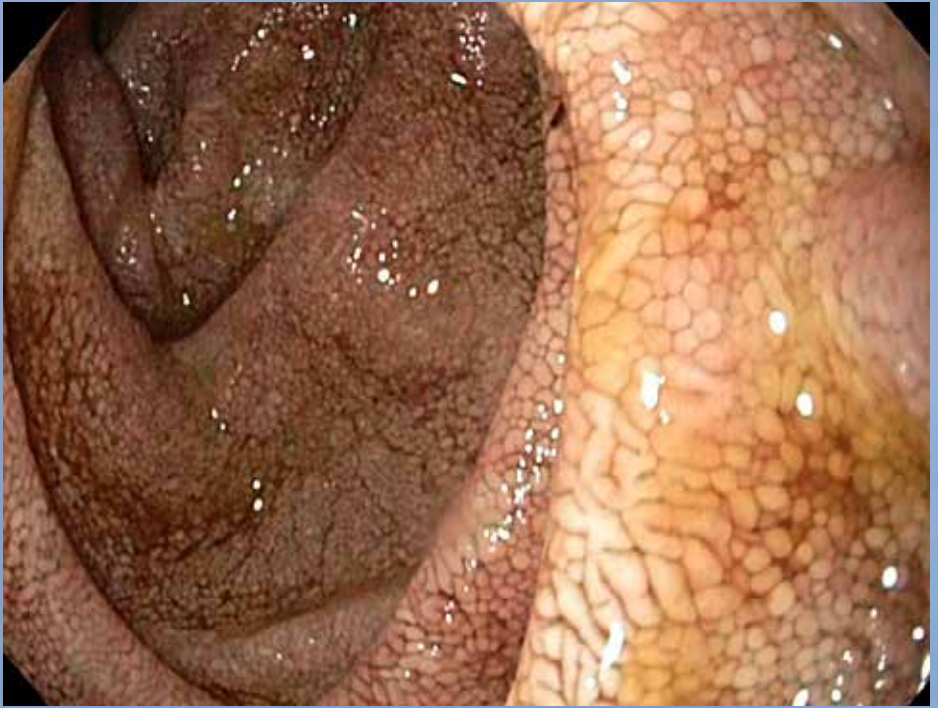

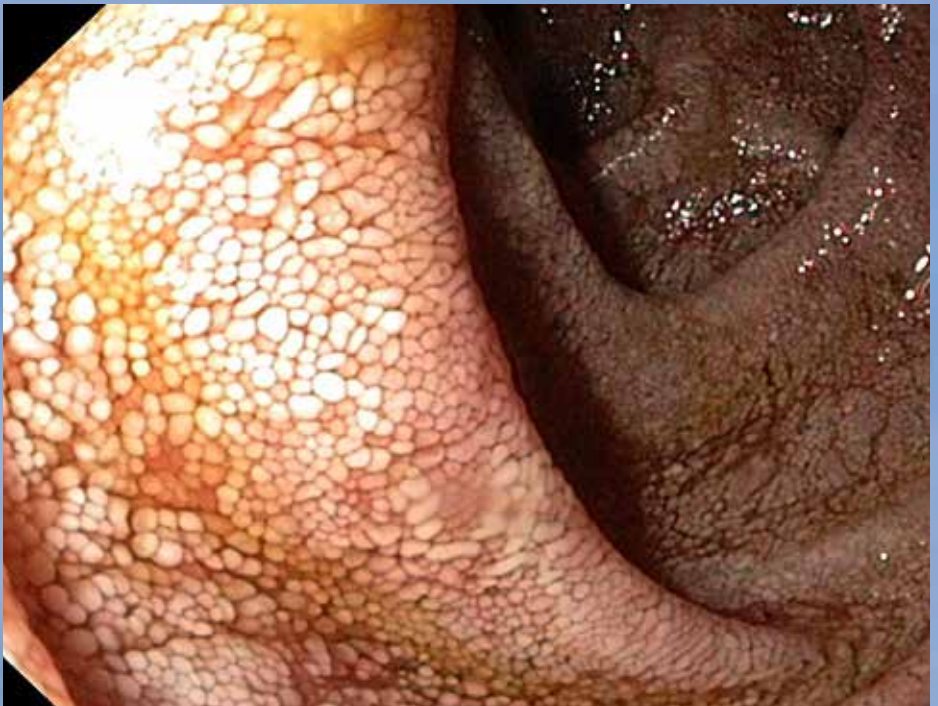

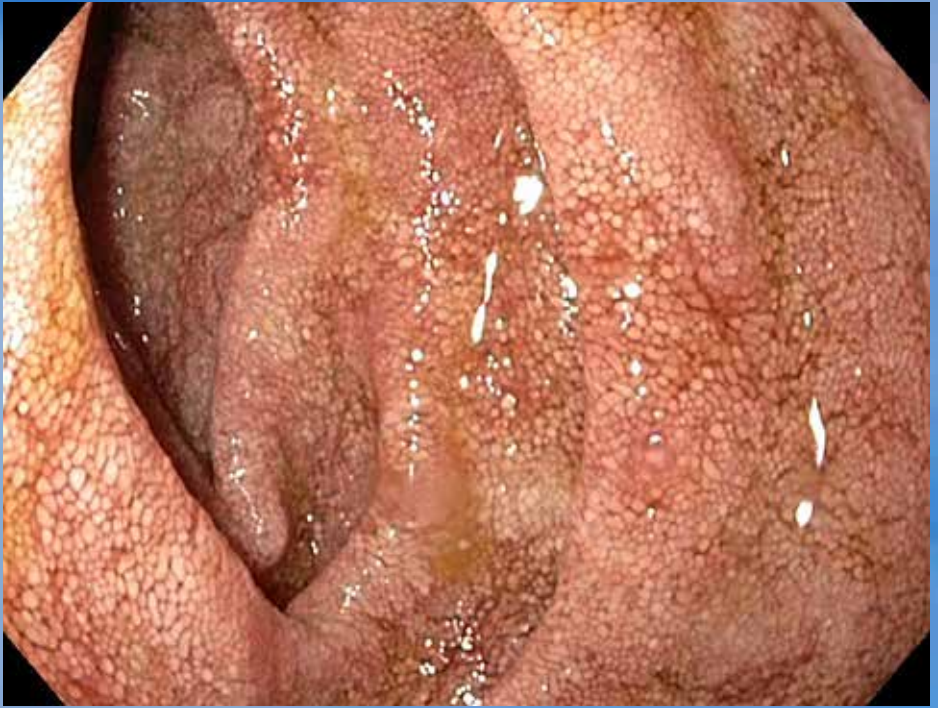

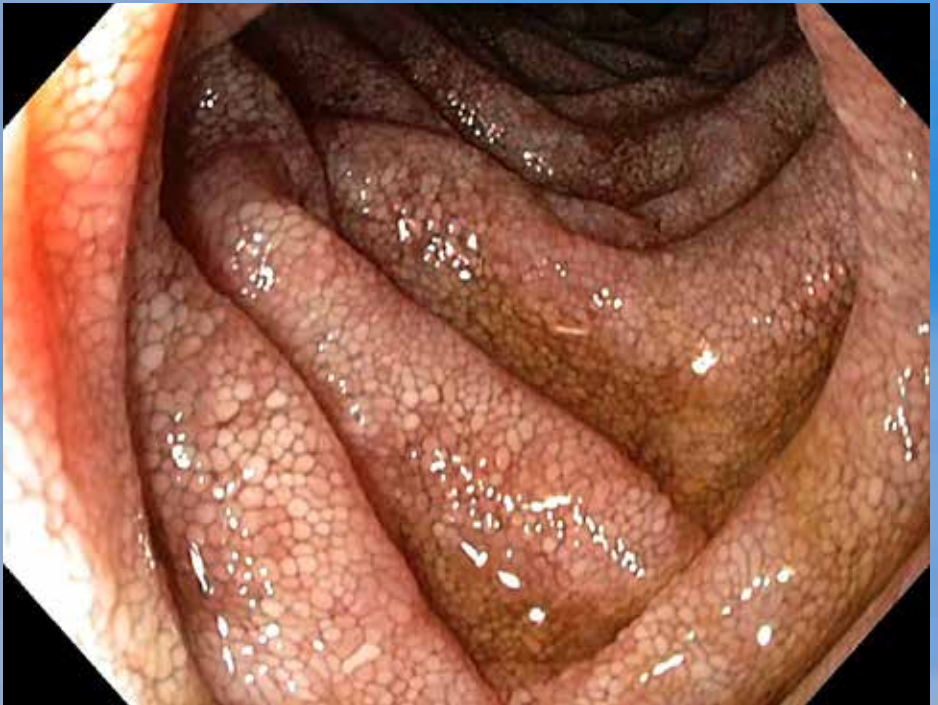

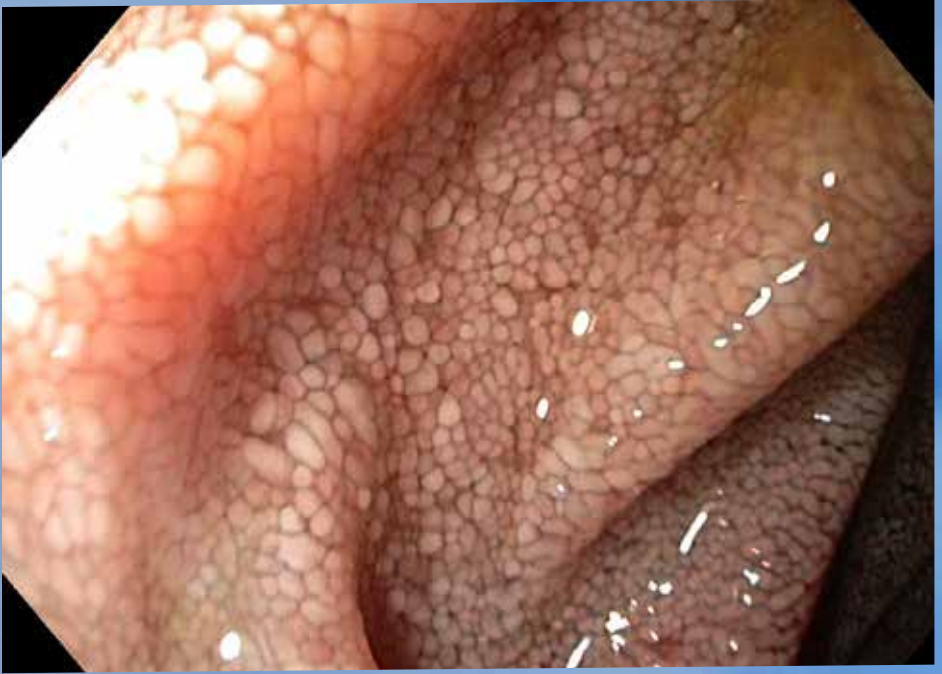

More images and slide-show:

<http://www.gastrolab.info/gall295.htm>

To publish these images, please contact  
SciencePhotoLibrary

<http://www.sciencephoto.com/>